What is the best diagnosis?

- A. Squamous cell carcinoma
- B. Hidradenocarcinoma
- C. Nodular basal cell carcinoma
- D. Proliferating pilar tumor
- E. Trichoblastoma

Hidradenocarcinoma, Low Grade

Broad nests
of
malignant
squamous
cells



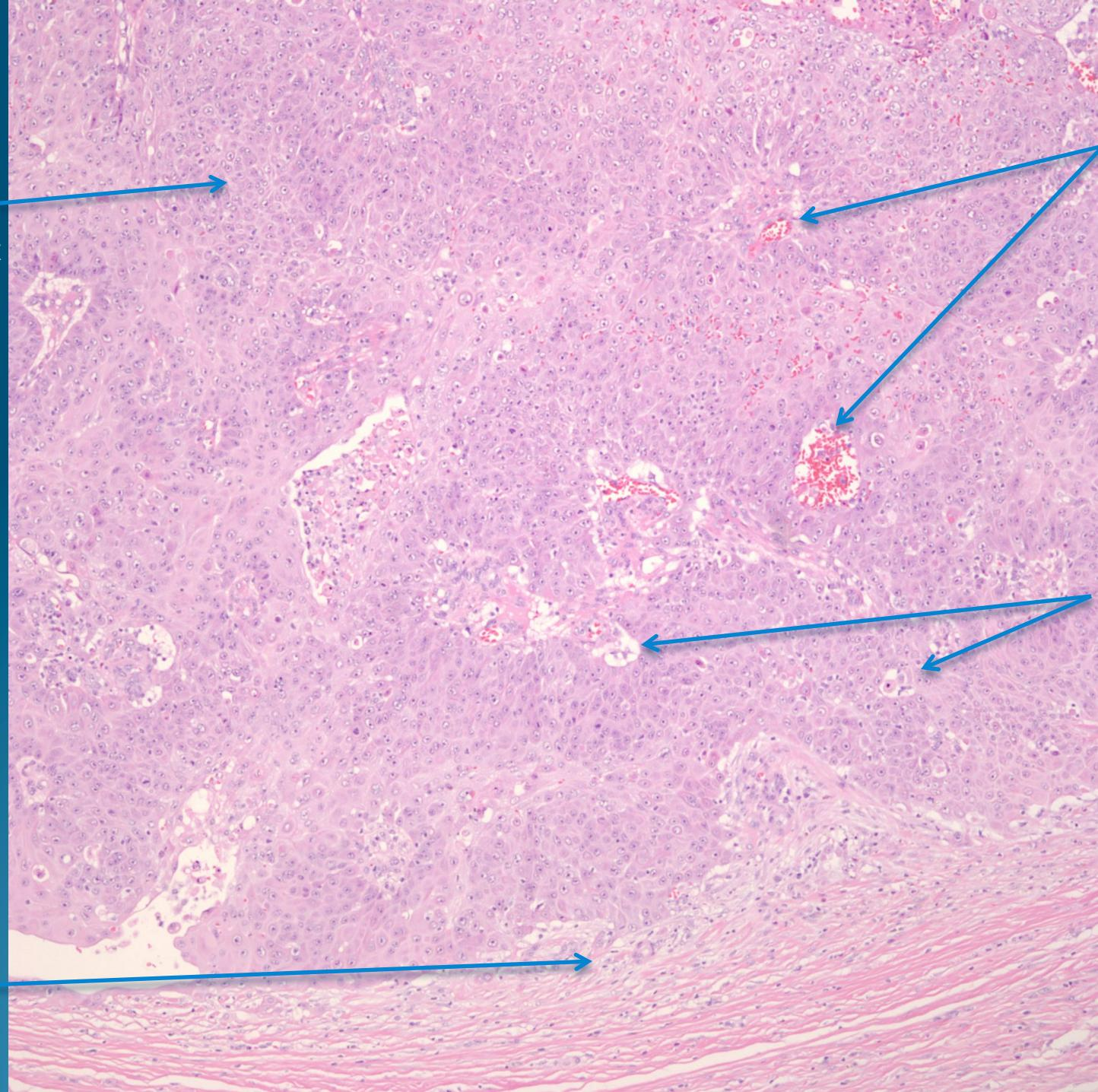

Increased
Vascularity

Growth as
Nests and
May show
Focal
ductal
change

Invasive
Growth
Pattern